Guy's and St Thomas' NHS
NHS Foundation Trust

Evelina Children's Hospital
St Thomas' Hospital
Lambeth Palace Road
London SE1 7EH
Tel: 020 7188 7188

GSTFT Clinical Practice Guideline

Guidelines for the evaluation and Treatment for Suspected Osteomyelitis in Sickle Cell Disease

Date: 1 May 2009
Review date: 1 May 2011
Authors: Dr B Inusa, Dr J.Criddle, Dr L. MacDonald, Dr W. Jan
Speciality: General Paediatrics & Haemoglobinopathies
Directorate: Children's and Genetics
Pages: 3

St Thomas' Hospital Dept Paediatrics

Suspected Osteomyelitis in Sickle Cell Disease

Guideline for the evaluation & treatment

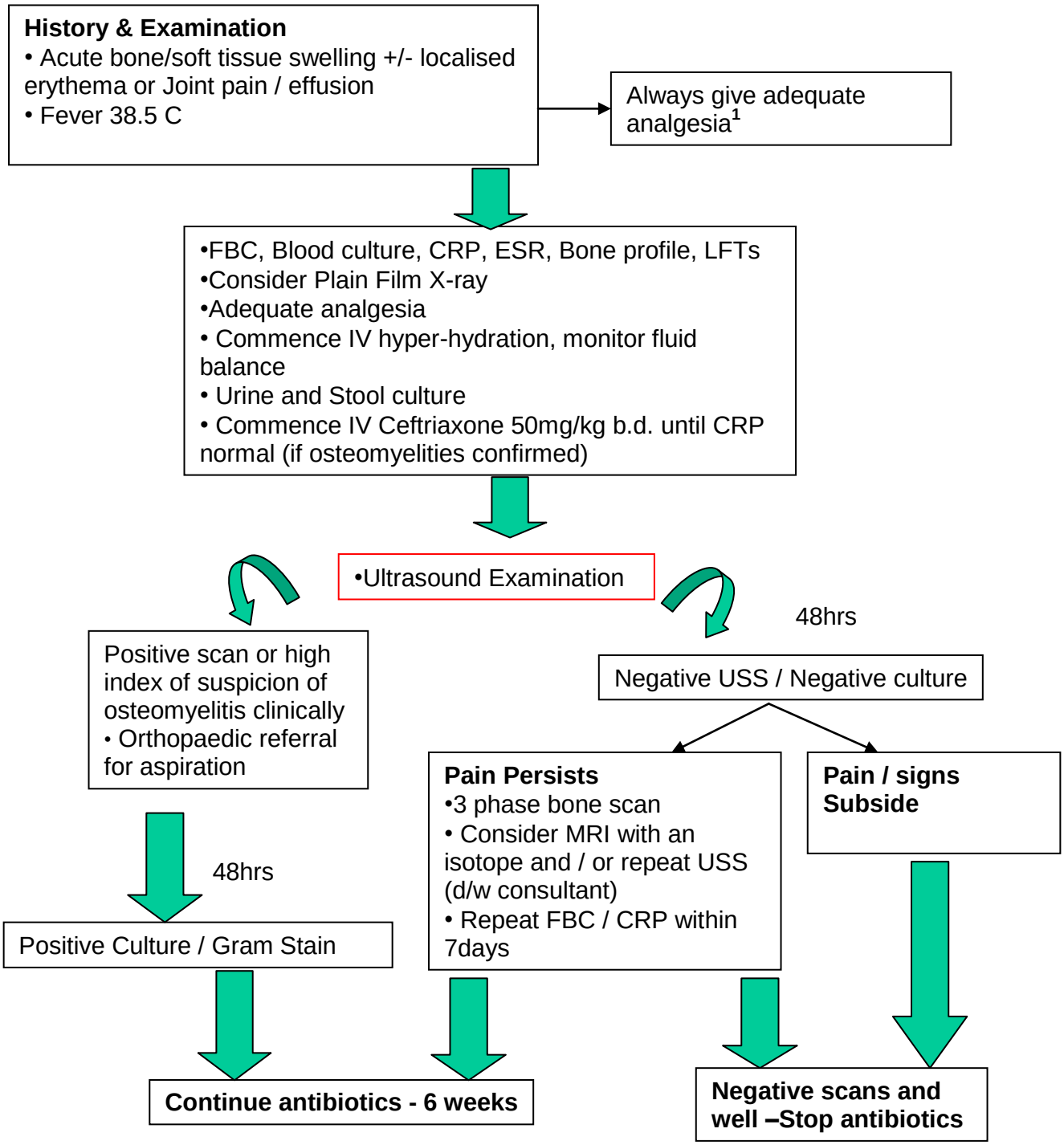

References

1. The diagnostic role of gandolinium enhanced MRI in distinguishing between acute medullary bone infarct and osteomyelitis. Umans H, Haramati N, Flusser G. Magn Reson Imaging. 2000 Apr;18(3):255-62

2 Differentiation between Bone infarction and acute osteomyelitis in children with sickle-cell disease with use of sequential radionuclide bone-marrow and bone scans
D L. Skaggs,, S K Kim, N W Greene, D Harris, J H Miller J of Bone and Joint Surgery 83:1810 - 1813 (2001)

3 Differentiation of bone infarct from infection in a child in sickle cell disease S W Berezin, G R Buchanan The Paediatric Infectious Disease Journal 15 (8) 724-725 1996

4 The value of Ultrasound and aspiration in differentiating vaso-occlusive crisis and osteomyelitis in sickle cell disease patients. MMY Booz, V Hariharan, AJ Aradi, AA Malki Clinical Radiology 1999 54, 636-639

5 A prospective study of Soft-Tissue Ultrasonography in sickle cell disease with suspected osteomyelitis. RR William, SS Hussein, WD Jeans, YA Wali et al Clinical Radiology (2000) 55, 307-310

6 Multimodality imaging of osteomyelitis Elgazzar AH et al Eur J Nucl Med 1995 sep22(9):1043-63

Drs B. Inusa , J.Criddle, , L. MacDonald, and W. Jan: REVIEW date May 2011